Detection of the nonsense mutation of OPA3 gene in Holstein Friesian cattle with dilated cardiomyopathy in Japan

Noriyuki HORIUCHI¹), Daishiro KUMAGAI¹), Kotaro MATSUMOTO²), Hisashi INOKUMA²), Hidefumi FURUOKA¹) and Yoshiyasu KOBAYASHI¹*

¹⁾Department of Basic Veterinary Medicine, Obihiro University of Agriculture and Veterinary Medicine, Obihiro 080–8555, Japan ²⁾Department of Clinical Veterinary Medicine, Obihiro University of Agriculture and Veterinary Medicine, Obihiro 080–8555, Japan

(Received 16 March 2015/Accepted 20 April 2015/Published online in J-STAGE 1 May 2015)

ABSTRACT. Bovine dilated cardiomyopathy (DCM) is an autosomal recessive genetic disorder causing congestive heart failure and subsequent death. Recently, a nonsense mutation c.343C>T in the bovine optic atrophy 3 (OPA3) gene had been reported to cause the DCM in Holstein cattle in Switzerland. However, the mutation has not been confirmed in bovine DCM outside Switzerland. Nine Holstein Friesian cows that were macroscopically and histologically diagnosed with or suspected of DCM and 12 control cows kept in Japan were tested for the mutation. The mutation surrounding OPA3 DNA fragment was amplified by PCR and subjected to direct sequences. The homogeneous c.343C>T mutation was proved to occur in all the affected cows and not in the control cows. The present study is the first report of the mutation in the DCM affected cows outside Switzerland.

KEY WORDS: cattle, dilated cardiomyopathy, nonsense mutation, OPA3 gene

doi: 10.1292/jvms.15-0150; J. Vet. Med. Sci. 77(10): 1281-1283, 2015

Bovine dilated cardiomyopathy (DCM) is a primary myocardial disorder causing congestive heart failure and subsequent death [3, 7, 13]. It has been reported in Holstein-Friesian cattle worldwide [2, 6, 8–10], including Japan [7, 14]. Although pedigree analyses had indicated an autosomal recessive mode of inheritance [6], the causative gene had not been detected for a long while. Recently, the nonsense mutation c.343C>T in the bovine optic atrophy 3 (OPA3) gene has been reported to cause the DCM in Holstein cattle in Switzerland [15]. In brief, the 115th triplet of OPA3 transcript variant 2 cDNA normally consists of cytosine, adenine and guanine, and codes glutamine. When the first base of the triplet, corresponding to 343th base of the mRNA, substitutes thymine, the triplet converts to nonsense codon, which is thought to lead to nonsense mediated decay of OPA3, and finally cause DCM [15]. In Japan, an autosomal recessive mode of inheritance of DCM had been reported [7]; however, the causative gene has not been confirmed. The aim of the present study is to make sure whether the same gene mutation occurs in the cattle affected with DCM in Japan or not.

A total of 9 Holstein Friesian cows that were diagnosed with or suspected of DCM, were selected from the past case collections of our laboratory (Table 1) and tested for the OPA3 gene mutation. According to the following criteria that were described as characteristic lesions of DCM; dilated chambers (Fig. 1A), hypertrophy and occasional vacuolation of cardiac muscle fibers with interstitial fibrosis and edema (Fig. 1B) [7, 12, 13], the case Nos. 3-9 were definitively diagnosed with DCM, and the case Nos. 1 and 2 were suspected of DCM but definitive diagnoses were suspended owing to their age: they were younger than common age at onset between 2-3 to 5 years [2, 7, 9, 13, 15]. All the affected cows were bred in Hokkaido prefecture and admitted to Obihiro University of Agriculture and Veterinary Medicine from June 1995 to April 2012. The detailed histopathological and ultrastructural studies of the 4 cows (Nos. 5, 6, 8 and 9) were previously reported in 2001 [7]. Also, the clinical symptoms and histopathological features of the case No. 1 were reported in 2014 [11]. DNA from 7 frozen myocardial samples (Nos. 3–9) and a formalin fixed paraffin embedded sample (No. 2) were isolated using Nucleospin Tissue (Macherey-Nagel, Düren, Germany). DNA from a blood sample (No. 1) was isolated using Nucleospin Blood (Macherey-Nagel). Exon 2 of OPA 3 gene surrounding c.343C>T mutation was amplified by PCR with OPA3 v2 forward (5' CTG CAG CTC CTC CAG GTC) and OPA3 v2 reverse (5' CCT GAA CGC ACA ACC TGA C) primers [15]. The PCR amplifications were performed in 50 μl reactions using 1 μl of DNA template, 5 μl of 10× PrimeSTAR GXL buffer, 0.2 mM of each dNTP, 12.5 pmol of each forward and reverse primer, and 1.25 U of PrimeSTAR GXL DNA polymerase (Takara Bio, Otsu, Japan). The thermal cycling profile consisted of an initial denaturation step at 98°C for 5 min, followed by 30 cycles of 10 sec denaturation at 98°C, 15 sec of annealing at 65°C and a 25 sec extension at 68°C. The presumed length of the PCR product was 354 bp. After confirming the length of the PCR products by agarose gel electrophoresis, they were purified using PCR clean-Up Gel extraction (Macherey-Nagel). Direct sequencing of the purified amplicons

^{*}CORRESPONDENCE TO: KOBAYASHI, Y., Department of Basic Veterinary Medicine, Obihiro University of Agriculture and Veterinary Medicine, 080–8555 Obihiro, Japan. e-mail: kyoshi@obihiro.ac.jp ©2015 The Japanese Society of Veterinary Science

This is an open-access article distributed under the terms of the Creative Commons Attribution Non-Commercial No Derivatives (by-nc-nd) License http://creativecommons.org/licenses/by-nc-nd/3.0/.

		1 5	6 51	
Case No.	Sex	Age	diagnoses	Genotype
1 ^{a)}	female	1y4m	suspected of DCM	TT
2	female	2y2m	suspected of DCM	TT
3	female	2y8m	DCM	TT
4	female	2y9m	DCM	TT
5 ^{b)}	female	3y11m	DCM	TT
6 ^{b)}	female	4y1m	DCM	TT
7	female	4y11m	DCM	TT
8 ^{b)}	female	6y2m	DCM	TT
9 ^{b)}	female	6y5m	DCM	TT
C1	female	1y4m	chronic bronchopneumonia	CC
C2	female	1y8m	_	CC
C3	female	2y10m	abdominal multiple abscesses	CC
C4	female	2y2m	chronic suppurative interstitial nephritis	CC
C5	female	3y10m	chronic cystitis, pulmonary abscess	CC
C6	female	3y2m	_	CC
C7	female	4y0m	peritonitis	CC
C8	female	4y4m	chronic sinusitis	CC
C9	female	5y4m	actinobacillosis	CC
C10	female	5y8m	chronic suppurative pyelonephritis	CC
C11	female	6y0m	peritonitis	CC
C12	female	6y8m	peritonitis	CC

Table 1. The cases of the present study and the determined genotype of OPA3 c.>343

-: no significant lesion responsible for clinical signs, a) the clinical symptoms and histopathological features were reported in 2014 [11], b) the histopathological and ultrastructural study was reported in 2001 [7].

was performed in both directions with the ABI prism Big Dye Terminator cycle sequencing Ready Reaction kit v. 3.1 (Applied Biosystems, Foster City, CA, U.S.A.) and run on an ABI Prism 3130 Genetic Analyzer (Applied Biosystems) at a commercial laboratory (Hokkaido System Science Co., Ltd., Sapporo, Japan). The DNA sequences were analyzed using Sequence Scanner Software Version 2.0 (Applied Biosystems). The blood samples of 12 cows without heart failure were also subjected to the test (Table 1).

The sequencing analysis revealed a G>A mutation at the 117th base of the PCR-amplified DNA fragment in the present DCM-affected cows (accession number LC033513) (Fig. 2) in comparison with the control cows and a normal genomic DNA sequence, which was quoted from Bos taurus breed Hereford chromosome 18, alternate assembly Btau 4.6.1 (NC 007316.5). The 117th locus was a corresponding locus to the 343th base of a bovine OPA3 transcript variant 2 mRNA, and a G>A mutation at the locus was corresponding to C>T mutation on the mRNA. Therefore, the revealed mutation was the same gene mutation in DCM-affected cattle in Switzerland [15]. No overlapping wave forms at the locus. Control cows had no mutations. Thus, the present DCMcows were the 343TT genotype, and control cows were the 343CC genotype. No other mutation was found in other regions of amplified DNA fragment.

The c.343C>T mutation in OPA3 gene has been reported as the causative gene mutation of bovine DCM [15]. However, the mutation was not reported outside the Switzerland. The present study revealed the same mutation occurred in the DCM-affected cows in Japanese herd of Holstein Friesian cattle. Despite that the pathological characteristics of DCM had been well described in previous reports [7, 12, 13], we sometimes encountered a difficult case for definitive diagnosis, especially in the young cases, such as case Nos. 1 and 2, because the histological features are not critically specific to the DCM. Taking into account that all the DCM-affected cattle in Switzerland and Japan had the same point mutation, the causative gene defect of bovine DCM may be the c.343C>T mutation of OPA3, and the present direct sequencing test of the OPA3 mutation locus will be the important diagnostic criteria for the DCM. In addition, the sequencing method is reported to be applicable to carrier detection [15]: the 343CT genotype shows overlapped wave of cytosine and thymine at the locus by the sequencing analysis. A suspected carrier was not found in the present study. On the other hand, it was likely that un-detected carrier might exist in the Japanese herd of cattle and bear the 343TT genotype rather than discontinuous variation happened to make the genotype. The direct genetic test may facilitate surveillance of the mutation within the cattle population in Japan.

OPA3 is one of the genes related to human hereditary optic atrophy and is reported to be the causative gene of the type III 3-methylglutaconic aciduria, which is a neuroophthalmologic syndrome in human, also known as Costeff optic atrophy syndrome [1]. In experimental animals, a mutant mouse carrying a missense mutation in the OPA3 gene is generated and reported to develop DCM-like cardiomyopathy [5]. According to the previous reports, the OPA3 protein was mitochondrial membrane associated protein in human [16] and rodent [4], and was indicated to have a crucial role in fission [16]. Ultrastructural abnormality of mitochondria within the myocardium also had been reported in the DCM-

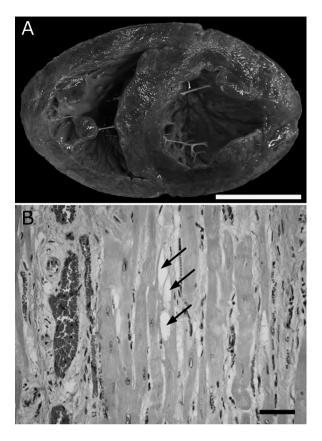

Fig. 1. Pathological features of DCM. A) Macroscopic appearance of DCM affected heart. Case No. 1. Both ventricle chambers are distinctively dilated. Bar, 5 cm. B) Histological features of DCM affected heart. Hypertrophy and vacuolation (arrows) of cardiac muscle fibers with interstitial fibrosis are observed. Hematoxylin and eosin. Case No. 1. Bar, 50 μm.



Fig. 2. Comparison of the part of sequences of registered genomic DNA of normal cow (NC_007316.5) and amplified DNA fragment of the DCM-affected cows of the present study (LC033513) and control cows. Arrow indicates the 117th base of the PCR-amplified DNA fragment. A G>A mutation at the locus in the affected cow was revealed. Bars indicate identical base to that of normal.

affected cows [7]. Furthermore, the 4 cows, which were described in the report [7], were proved to be 343 TT genotypes in the present study. Although the relationship between OPA3 and mitochondria is not clear, the function of OPA3 may be an important key to investigate the bovine DCM.

REFERENCES

- Anikster, Y., Kleta, R., Shaag, A., Gahl, W. A. and Elpeleg, O. 2001. Type III 3-methylglutaconic aciduria (optic atrophy plus syndrome, or Costeff optic atrophy syndrome): identification of the OPA3 gene and its founder mutation in Iraqi Jews. *Am. J. Hum. Genet.* 69: 1218–1224. [Medline] [CrossRef]
- Bradley, R., Jefferies, A. R., Jackson, P. G. and Wijeratne, W. V. 1991. Cardiomyopathy in adult Holstein Friesian cattle in Britain. J. Comp. Pathol. 104: 101–112. [Medline] [CrossRef]
- Buczinski, S., Rezakhani, A. and Boerboom, D. 2010. Heart disease in cattle: diagnosis, therapeutic approaches and prognosis. *Vet. J.* 184: 258–263. [Medline] [CrossRef]
- Da Cruz, S., Xenarios, I., Langridge, J., Vilbois, F., Parone, P. A. and Martinou, J. C. 2003. Proteomic analysis of the mouse liver mitochondrial inner membrane. *J. Biol. Chem.* 278: 41566– 41571. [Medline] [CrossRef]
- Davies, V. J., Powell, K. A., White, K. E., Yip, W., Hogan, V., Hollins, A. J., Davies, J. R., Piechota, M., Brownstein, D. G., Moat, S. J., Nichols, P. P., Wride, M. A., Boulton, M. E. and Votruba, M. 2008. A missense mutation in the murine Opa3 gene models human Costeff syndrome. *Brain* 131: 368–380. [Medline] [CrossRef]
- Dolf, G., Stricker, C., Tontis, A., Martig, J. and Gaillard, C. 1998. Evidence for autosomal recessive inheritance of a major gene for bovine dilated cardiomyopathy. *J. Anim. Sci.* 76: 1824–1829. [Medline]
- Furuoka, H., Yagi, S., Murakami, A., Honma, A., Kobayashi, Y., Matsui, T., Miyahara, K. and Taniyama, H. 2001. Hereditary dilated cardiomyopathy in Holstein-Friesian cattle in Japan: association with hereditary myopathy of the diaphragmatic muscles. *J. Comp. Pathol.* **125**: 159–165. [Medline] [CrossRef]
- Kümper, H. and Bahnemann, R. 1992. [Myocardial fibrosis of cattle in Hesse]. *Tierarztl. Prax.* 20: 254–258 (in German). [Medline]
- Leifsson, P. S. and Agerholm, J. S. 2004. Familial occurrence of bovine dilated cardiomyopathy in Denmark. J. Vet. Med. A Physiol. Pathol. Clin. Med. 51: 332–335. [Medline] [CrossRef]
- McLennan, M. W. and Kelly, W. R. 1990. Dilated (congestive) cardiomyopathy in a Friesian heifer. *Aust. Vet. J.* 67: 75–76. [Medline] [CrossRef]
- Miura, S., Kumagai, D., Horiuchi, N., Shitamura, K., Kobayashi, Y. and Inokuma, H. 2014. Cardiomyopathy with muscular degeneration of tongue and diaphragm in a Holstein cow. *Juichikusan Shinpo* 67: 445–448 (in Japanese).
- Nart, P., Williams, A., Thompson, H. and Innocent, G. T. 2004. Morphometry of bovine dilated cardiomyopathy. J. Comp. Pathol. 130: 235–245. [Medline] [CrossRef]
- Nart, P., Thompson, H., Barrett, D. C., Armstrong, S. C. and McPhaden, A. R. 2004. Clinical and pathological features of dilated cardiomyopathy in Holstein-Friesian cattle. *Vet. Rec.* 155: 355–361. [Medline] [CrossRef]
- Nomura, Y., Une, Y., Shirota, K., Ishikawa, S. and Watanabe, M. 1985. Dilated cardiomyopathy in Holstein-Friesian cattle. *Heart Vessels* 1: 127–129. [CrossRef]
- Owczarek-Lipska, M., Plattet, P., Zipperle, L., Drögemüller, C., Posthaus, H., Dolf, G. and Braunschweig, M. H. 2011. A nonsense mutation in the optic atrophy 3 gene (OPA3) causes dilated cardiomyopathy in Red Holstein cattle. *Genomics* 97: 51–57. [Medline] [CrossRef]
- Ryu, S. W., Jeong, H. J., Choi, M., Karbowski, M. and Choi, C. 2010. Optic atrophy 3 as a protein of the mitochondrial outer membrane induces mitochondrial fragmentation. *Cell. Mol. Life Sci.* 67: 2839–2850. [Medline] [CrossRef]